Class Room Newer Options in Management of Fibroid Uterus

Nalini A P*, Kavitha Karthikeyan**

*Professor, **Assistant Professor, Chettinad Hospital & Research Institute, Chennai, India



Dr.A.P.Nalini is Professor of Obstetrics and Gynaecology at Chettinad Hospital and Research Institute. She retired as a professor from Stanley Medical College. She has been an undergraduate and postgraduate teacher for three decades.

Corresponding author - A.P.Nalini (nalinialex@yahoo.co.in) Chettinad Health City Medical Journal 2016; 5(3): 153 - 156

Introduction

Leiomyoma, commonly referred to as fibroid is a benign monoclonal tumor arising from uterine myometrial cells. The true prevalence cannot be estimated as there are a lot of asymptomatic patients in whom fibroids may be an incidental sonographic finding. Lifetime risk of a female >45 years acquiring fibroid uterus is 60% with an average of 40 to 80% incidence at 50years.1 Fibroids can be intramural, submucous or subserous depending on the location within the uterus. Rarely, we also encounter cervical, broad ligament and parasitic fibroids. There is a definite genetic predisposition for the origin of fibroids with further growth stimulated by estrogen, progesterone and growth factors like IGF 1 and IGF 2. Common symptoms include heavy menstrual bleeding, dysmenorrhea, pelvic pain, urinary disturbances and pressure symptoms. They can also be associated with problems subfertility reproductive like and Fibroids miscarriage.² can underao degeneration, torsion, hemorrhage, infection and very rarely malignant transformation.

The most frequently used investigation for diagnosis is transabdominal and transvaginal ultrasound.³ It can be supplemented by saline infusion for precise diagnosis of sub mucous fibroids. MRI is the most accurate modality for evaluating uterine myomas with sensitivity of 88% - 93% and specificity of 66% - 91%.4 Symptomatic fibroids and asymptomatic ones that enlarge the uterus to >14 weeks size require treatment. Previously, the standard treatment for fibroids has always been surgical, like myomectomy or hysterectomy. Fibroids are still the most common indication for hysterectomy. ^{5,6} Hysterectomy is associated with perioperative and postoperative morbidity and mortality.⁶ Hysterectomy can be done by abdominal, vaginal and laparoscopic approaches. Myomectomy is the conservative surgical procedure done with the aim of preserving the uterus. It can be done by hysteroscopic, vaginal, abdominal and laparoscopic routes. Surgical treatment is a major public health cost.7 Symptomatic patients with small fibroids can be expectantly managed with analgesics and antifibrinolytics⁸. There are a wide range of options between expectant management and surgery. The gynecologist has a significant role in proper counselling and aiding the patient for choosing the appropriate management.

Medical Management

Drugs for managing fibroids can be used safely only for short term with temporary benefits in certain situations like medically unfit perimenopausal patients, preoperatively to reduce the size of fibroids and as a part of research. Antifibrinolytics like tranexamic acid , combined oral contraceptives (COC) and progesterones have been used to reduce blood loss associated with uterine fibroids. The effect of COCs and progesterone in reducing the size of fibroids is not documented.⁹

Mirena Intrauterine system (IUS)

The levonorgesterol containing IUS has shown to reduce menstrual blood loss by 74% over 3months without systemic side effects of progesterones¹⁰. Insertion of the device may require anesthesia at times, which is overcome by recently available equivalents like Emily. There is difficulty expected during insertion especially in I arge myomas distorting the cavity. Expulsion of the device is also noted in these patients. No significant reduction in myoma or uterine volume was observed in these patients even after 1 year of use.¹¹

GnRH analogues

GnRH analogues like leuprolide acetate cause inhibition of pituitary gonadal axis and reduce the size of fibroids temporarily¹², and can be used preoperatively. Hysterectomy becomes easier with reduced blood loss, but in those planned for myomectomy cleavage plane is lost and dissection becomes difficult. Smaller myomas temporarily get unnoticed but recur later. Taking into consideration the cost, side effects like menopausal symptoms and bone demineralization with long term use, they should be used in carefully chosen patients.

Selective estrogen receptor modulators (SERM)

SERMs such as raloxifene and ormeloxifene have been tried with the hypothesis that they modulate estrogen receptors in fibroids, causing shrinkage. Raloxifene has been shown to reduce fibroid size in postmenopausal and not pre menopausal women.¹³ Ormeloxifene in standard therapeutic dosage of 60 mg for a period of 6 months is effective in preventing

further growth of fibroids and reduces menstrual blood loss . It can be used as an interim treatment to delay surgery.¹⁴

Selective progesterone receptormodulators (SPRM)

There is recent biochemical evidence that progesterone stimulates fibroid growth. SPRMs of recent research in treatment of fibroids include mifepristone, asoprisnil, telapristone and ulipristal acetate.¹⁵ These drugs are associated with reduction in pain, bleeding and size of fibroids without side effects of estrogen deficiency as noted with GnRH analogues.

Mifepristone

This is an antiprogesterone used in doses of 5-50mg /day. A dose of 25 mg/day for 3 months effectively controls bleeding, reduces uterine and myoma volume, avoids blood transfusion and hysterectomy in many symptomatic patients.¹⁶ Patient compliance is good because of the low cost and low incidence of side effects. Endometrial hyperplasia is an adverse effect with long term use.

Ulipristal acetate

This SPRM has been approved for short term therapy of symptomatic fibroids.¹⁷ Daily dosage of 5-10 mg for three months showed effective control of bleeding and reduction in size of fibroids. Long term use causes cystic glandular dilatation of endometrium classified by pathologists as PAEC (PRM induced endometrial changes). These changes should not be considered as hyperplasia. More studies are needed to evaluate the effects on endometrium.

Aromatase inhibitors

It has been proven that fibroids have increased expression of aromatase enzyme. Drugs like letrozole and anastrozole block conversion of androgens to estrogens and cause shrinkage of fibroids.¹⁸ They are as effective as GnRH analogues but with less side effects. There is insufficient evidence about subsequent reproductive outcome.

Somatostatin analogues

There is a proven role for IGF1 and IGF2 in the initiation and growth of fibroids. Lanreotide, a long acting somatostatin analogue which reduces growth hormone secretion is shown to reduce myoma size.¹⁹ Not many side effects have been reported except gall stone formation. These group of drugs have a potential for novel therapy, for fibroid uterus.

Others

Use of Cabergoline ,a dopamine agonist reduced fibroid size by about 50% within 6 weeks²⁰. Gestrinone with antiestrogen and antiprogesterone properties has been reported to reduce myoma size by 60%²¹. This drug has androgenic side effects which will restrict its usage. Vitamin D and green tea extracts are observed to have potential role in treatment of fibroids. More clinical trials are required before we initiate their routine use in clinical practice²².

Minimally Invasive Procedures

Uterine artery embolization, Magnetic Resonance guided focused ultrasound therapy (MRgFUS) and myolysis are minimally invasive alternative procedures to surgery in the treatment of fibroids.

Uterine Artery Embolization

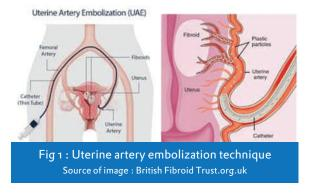

Uterine artery embolization (UAE) for fibroids also known as uterine fibroid embolization is an image guided minimally invasive procedure to treat symptomatic fibroids. Under fluoroscopy guidance embolic agents are injected into arteries that supply fibroids which cause them to shrink (Fig 1). The size has been reported to reduce by around 50%.²³ The procedure requires availability of a specially trained interventional radiologist. The ideal candidates are premenopausal women with symptomatic fibroids <24 weeks size, without coexistent endometriosis or adenomyosis. It is not indicated in postmenopausal women, pregnancy, infertility, renal diseases and those with allergy to the contrast. The advantages are it is a minimally invasive safe procedure with rapid recovery and permanent shrinkage of fibroids.

The procedure is done under local anesthesia supplemented with sedation. A catheter is introduced through femoral artery to reach the uterine artery and specifically to branches that supply the fibroid under fluoroscopy guidance. Polyvinyl alcohol particles or Trisacryl gelatin microspheres are injected into the catheter until they block blood flow to the fibroid. The duration of the procedure is around 1 hour and patients need to rest for 6 hours. Post procedure pelvic pain and fever require analgesic use for 2 weeks. Some patients have vaginal discharge and bleeding.²⁴ Immediate complications include hematoma formation, thrombosis, pseudoaneurysm, infection, post embolization syndrome - a flu like illness. Late complications include amenorrhea, premature menopause and adhesion formation . Fibroid expulsion occurs in 10% patients especially with submucous fibroids.

Magnetic resonance guided focused ultrasound procedure (MRgFUS)

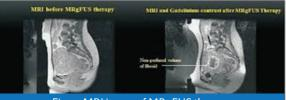

Fig 2 : MRI image of MRgFUS therapy Source of image : UCSF Radiology – University of California,

MRgFUS or High frequency focused ultrasound(HIFU) is a non invasive treatment option for fibroids. This uses high intensity focused ultrasound to destroy the fibroids under real time monitoring (Fig 2). Symptomatic fibroids preferably 1- 4 in number which are enhancing in MRI show good results²⁵. The procedure is contraindicated in patients with adhesions due to previous surgeries, pedunculated fibroids, co-existent adenomyosis and those in whom MRI is contraindicated. Effects on fertility is still unknown. The procedure is done under mild sedation . After proper positioning in MRI chamber, the frequency and acoustic power are modified to produce appropriate therapeutic temperature of 70 to 80°C which will induce tissue necrosis²⁶. Post procedure complications include skin burns, thermal bowel injury, Deep Vein Thrombosis and sciatic nerve damage. Shrinkage of fibroid may occur in over 3-4 months while pelvic pain, pressure symptoms and abdominal pain tend to resolve earlier.

Myolysis

Various forms of myolysis using cryotherapy, bipolar, radiofrequency, laparoscopy, MRI guided laser have been done with variable results.²⁷

VizAblate is a new transcervical device that combines real time intrauterine sonography with radiofrequency ablation for treatment of fibroids. This device avoids thermal injury to bowel and bladder. This can be considered for future use.²⁸

Laparoscopic USG guided radiofrequency volumetric thermal ablation of uterine myoma is done using a device Accessa²⁹. Further research is required to enable its wider usage.

Carbon dioxide and Nd: YAG laser are used for devascularizing myomas especially submucous types³⁰.

Uterine Artery Ligation

It is similar in principle and results to UAE but easier to perform. Simultaneous occlusion of uterine ovarian anastomosis achieved better resolution of symptoms with less effect on future fertility³¹.

References

- Parker WH. Etiology, symptomatology, and diagnosis of uterine myomas. FertilSteril. 2007;87(4):725-36
- National institute of health and clinical excellence. Uterine artery embolization for fibroids. London: NICE;2010.
- 3) Levens ED, Wesley, Premkumar A, Blocker W, Neiman CK. Magnetic resonance imaging and transvaginal ultrasound for determining fibroid burden: implication for research and clinical care: Am J Obstet Gynecol. 2009;200(5):53
- 4) Byun JY,Kim SE, Choi BG, Ko GY, Jung SE, Choi KH. Diffuse and focal adenomyosis:MR imaging findings. Radiographics.1999;19(Suppl 1):s161-70

- 5) Soliman AM, Yang H, Du EX, Kelkar SS, Winkel C. The direct and indirect costs of uterine fibroid tumors: A systematic review of the literature between 2000 and 2013. Am J Obstet Gynecol 2015;213(2):141-60.
- 6) Visvanathan D, Bown S, Cutner A. Review of the conservative surgical treatment of uterine fibroids. Rev Gynaecol Pract 2004;4(1):20–6
- 7) Versey MP, Villard-Mackintosh L, McPherson K, Coulton A, Yeates D. The epidemiology of hysterectomy; findings in a large cohort study.Br J Obstet gynecol. 1992;99:402-40
- 8) Swimms-Stewart D, Fletcher H. Counselling patients with uterine fibroids: a review of management and complications. Obstet Gynecol 2012;1-6
- 9) Friedman AJ, Daly M, Jineau–Norcross M, Gleuson R, Reun MS, Celoff M. Long term medical therapy in leiomyoma uterus: a prospective randomized study of leuprolide acetate depot plus either estrogen-progesterone or progesterone add back for 2 years. Hum Reprod. 1994;9(9):1618-25
- 10) Irwine GA, Campbell brown MB, Lumsden MA, Heikkilä A, Walker JJ, Cameron IT. Randomized comparative trial of the levonorgestrel intra uterine system and norethisterone for treatment of idiopathic menorrhagia. Br J Obstet Gynecol. 1998;105(6):592-8
- Marico T, Ohara N, Matsico H, Zu Q, Chen W, Sitruk-Ware R. Effects of levonorgestrol releasing system and progesterone receptor modulator on uterine leiomyomas. Contraception. 2007;75(6):s99-103
- 12) Rutldge SL, Spongy CY, Snow R. Leupride acetate treatment and myoma arterial size. Obstet Gynecol:1997;176:1026-29
- 13) Palomba S ,Sammartino A,Dicarlo C,Affinito P, Zullo F, Nappi C. Effects of raloxifene treatment in uterine leiomyomas in postmenopausal women. Fertil Steril. 2001;76(1);38-43
- 14) Dasgupta M, Karvo B, Biswas R, Bag T, Dutta S. Evaluation of the SERM ormeloxifene in the treatment of uterine fibroids in the reproductive age group. J Syndromes. 2016;3(2):5
- 15) Talaulikar VS, Manyonda I. Progesterone and progesterone receptor modulators in the management of symptomatic uterine fibroids. Eur J Obstet Gynecol Reprod Biol. 2012;165:135–140
- 16) Shika S, Neeru G, Ekta S, Mathur AS, Garima G. Effect of mifepristone in treatment of uterine myoma in perimenopausal women. J Midlife health 2013;4(1);22-6

- 17) Kalampolas T, Kamath M, Boutas L. Ulipristal acetate for uterine fibroids. A systematic review and meta analysis. Gynecol Endocrinol. 2016;3(2):91-6
- 18) Varelas FK, Papanicolaou AN, Vavatsi-Christaki N, Makedos GA, Vlassis GD. The effect of anastrazole on symptomatic uterine leiomyomata. Obstet Gynecol. 2007;110(3):643–9.
- 19) practice committee of the American Society for Reproductive Medicine and Society of Reproductive surgeons. Myomas and reproductive function. Fertil Steril. 2008;90(3):S125-30
- 20) Melli MS, Farzadi L, Madarek EO. Comparison of the effect of gonadotropin-releasing hormone analog (Diphereline) and Cabergoline (Dostinex) treatment on uterine myoma regression. Saudi Med J. 2007; 28(3):445-50.
- 21) La Marca A, Giulini S, Vito G, Orvieto R, Volpe A, Jasonni VM. Gestrinone in the treatment of uterine leiomyomata: effects on uterine blood supply. Fertil Steril. 2004; 82(6):1694-6
- 22) Sharan C, Halder SK, Thota C, Jaleel T, Nair S, Al-Hendy A. Vitamin D inhibits proliferation of human uterine leiomyoma cells via catechol-Omethyltransferase. Fertil Steril. 2011 Jan; 95(1):247-53
- 23) Goodwin SC, Spies JB, Worthington-Kirsch R, Peterson E, Pron G, Li S, et al. Uterine artery embolization for treatment of leiomyomata: long-term outcomes from the fibroid registry. Obstet Gynecol. 2008; 111(1):22-33.
- 24) Ravina JH, Herbreteau D, Ciraru-Vigneron N, Bouret JM, Houdart E, Aymard A, et al. Arterial embolisation to treat uterine myomata. Lancet. 1995; 346(8976):671-2.

- 25) Stewart EA, Gedroyc WM, Tempany CM, Quade BJ, Inbar Y, Ehrenstein T, et al. Focused ultrasound treatment of uterine fibroid tumors: safety and feasibility of a noninvasive thermoablative technique. Am J Obstet Gynecol. 2003; 189(1):48-54.
- 26) Tempany CM, Stewart EA, McDannold N, Quade BJ, Jolesz FA, Hynynen K. MR imaging-guided focused ultrasound surgery of uterine leiomyomas: a feasibility study. Radiology. 2003;226:897–905.
- 27) Goldfarb H. Myolysis Revisited. JSLS. 2008; 12(4): 426-30.
- 28) Garza-Leal JG, Toub D, Hernández L. Transcervical, intrauterine ultrasound-guided radiofrequency ablation of uterine fibroids with the VizAblate System: safety, tolerability, and ablation results in a closed abdomen setting. Gynecol Surg. 2011;8(3):327–34.
- 29) Chudnoff SG, Berman JM, Levine DJ, Harris M, Guido RS, Banks E. Outpatient procedure for the treatment and relief of symptomatic uterine myomas. Obstet Gynecol. 2013;121(5):1075–82
- 30) Donnez J, Squifflet J, Polet R, Nisolle M. Laparoscopic myolysis. Hum Reprod Update. 2000;6(6):609-13.
- Akinola OI, Fabamwo AO, Akinola RA, Ottun TA, Akinniyi A, Akpan AE. Uterine artery ligation for the treatment of fibroids. Acta Obstet Gynecol Scand. 2009;88(1):59-62.