

Case Report

A Rare Case of Acquired Gerbode Defect

Agalya S*, Sudha S*, Sanjay Theodore**, Ponnusamy TM**, Pradeep Nayar***, Prabhu M****

*Physician Assistant, **Sr.Consultant, Dept. of Cardio Thoracic & Vascular Surgery, ***Chief Interventional Cardiologist, Dept. of Cardiology, ****Chief consultant Cardiac Anaesthesiologist and Intensivist, Chettinad Super Speciality Hospital, Chennai, India.



Ms. Agalya. S completed her B.Sc Allied Health Sciences in cardiac technology from Chettinad Academy of Research and Education, Chennai and was awarded the Doctor Rajah Muthiah gold medal. Currently she is working as physician assistant in the Department of Cardiothoracic and Vascular Surgery, Chettinad Super Speciality Hospital.

Corresponding author - Sanjay Theodore (sanjayawake@gmail.com)

Chettinad Health City Medical Journal 2015; 4(4): 194 - 195

Abstract

In this case report, we describe a rare case of acquired intracavitary shunt from the left ventricle to the right atrium that was found four months after aortic valve replacement surgery. This comprises less than 1% of all congenital heart defects.

Key Words: Gerbode defect, Direct and indirect type

Introduction

A rare intracavitary shunt from the Left ventricle to the right atrium was first described by Gerbode in 1958¹. Acquired Gerbode defects are more common than congenital form². Acquired defects can occur after trauma, endocarditis and valve replacement surgeries³.

Case Report

A 70-year-old man who presented with dyspnea on exertion (NYHA III) was diagnosed to have Calcific Aortic Stenosis. His routine blood investigations were within normal limits. Chest X ray showed mild cardiomegaly and dilated ascending aorta. Transthoracic echocardiogram showed calcific Aortic stenosis (Aortic Valve pressure gradient -111mm Hg) with mild eccentric regurgitation and concentric left ventricular hypertrophy (fig - 1). Left ventricular function was good (EF-69%). Patient underwent Aortic valve replacement with a 21mm Bioprothetic valve after decalcification of the annulus. He made an uneventful recovery and discharged on the sixth postoperative day. His Trans esophageal Echocardiography (TEE) showed normal valve and LV function.

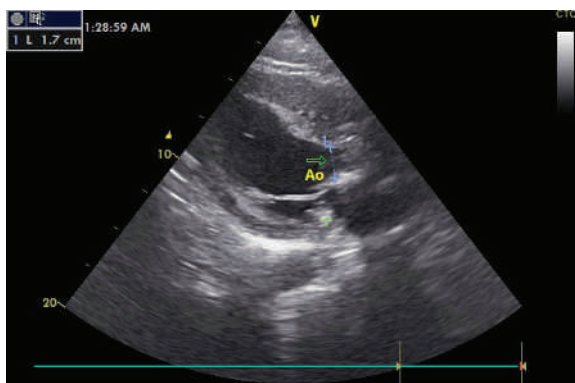

Fig - 1: Pre Op TEE showing calcific aortic annulus and intact septum

At his Four-month review, the Trans thoracic Echocardiogram (TTE) showed a small shunt between the Left ventricle and the Right atrium (fig 2). The gradient across the defect (4mm in size) was 102mmHg. There was no dilation of right atrium and right ventricle. He did not have a murmur and was asymptomatic. It was decided to follow up the patient, with no immediate intervention.

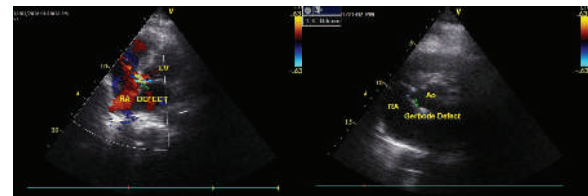

Fig - 2: TTE showing direct type Gerbode defect

Discussion

Left ventricular to right atrial shunt comprises less than 1% of all congenital heart defects³. However acquired shunt after infective endocarditis, trauma, valve replacement and Myocardial Infarction are relatively more common⁴.

Patient with acquired Gerbode defect are often symptomatic and present with symptoms and signs of congestive failure and heart block. The onset of the defects is usually after two months but less commonly occur even a year after the primary insult⁴.

The relative apical insertion of the Tricuspid septal leaflet divides the Membranous septum into two portions, the upper ventriculo-atrial and lower interventricular. The indirect Gerbode defect (congenital form), the defect is below the septal leaflet and in the direct type (acquired) the defect is above the septal leaflet⁵.

The diagnosis is commonly made by echocardiography, the TEE being superior to TTE. Cardiac Magnetic Resonance Imaging and catheterisation may be used in difficult cases especially when there is a valve in situ⁶.

In a review of literature, Yuan et al found that there was a significant difference in outcome, with a trend towards a higher mortality in conservatively managed patients with acquired defects compared to congenital defects⁴. However Toprak et al recommended that asymptomatic patients can be managed conservatively with close follow up, especially if Right atrium and Right ventricle are not dilated and the Qp/Qs (Pulmonary-Systemic flow ratio) is <1.5⁷.

In conclusion, Gerbode defects are rare, acquired defects are relatively more common and can have significant clinical impact. Most of these defects are likely to be diagnosed with increasing index of suspicion and improved imaging modalities.

References

- 1) Gerbode F, Hultgren H, Melrose D, Osborn J. Syndrome of left ventricular-right atrial shunt: successful surgical repair of defect in five cases with observation of bradycardia on closure. *Ann Surg.* 1958; 148: 433–436.
- 2) Demirkol S, Gurkan Yesil F, Bozlar U, et al. Multimodality imaging of a congenital Gerbode defect. *Kardiol Pol.* 2013;71:104.
- 3) Pursnani AK, Tabaksblat M, Saric M, Perk G, Loulmet D, Kronzon I. Acquired Gerbode defect after aortic valve replacement. *J Am Coll Cardiol* 2010;55(25):145.
- 4) Yuan SM. Left ventricular to right atrial shunt (Gerbode defect): congenital versus acquired. *Postepy Kardiol Interwencyjne.* 2014; 10(3): 185–194.
- 5) Abhay Tidake, Pranil Gangurde, Ajay Mahajan, Gerbode Defect—A Rare Defect of Atrioventricular Septum and Tricuspid Valve. *J Clin Diagn Res.* 2015 Sep; 9(9): OD06–OD08.
- 6) Dadkhah R, Friart A, Leclerc JL, et al. Uncommon acquired Gerbode defect (left ventricular to right atrial communication) following a tricuspid annuloplasty without concomitant mitral surgery. *Eur J Echocardiogr.* 2009;10:579–81.
- 7) Toprak C, Kahveci G, Akpınar S, et al. Concomitant gerbode-like defect and anterior mitral leaflet perforation after aortic valve replacement for endocarditis. *Echocardiography.* 2013;30:E231–5